# Juvenile Nasopharyngeal Angiofibroma: Imaging Characteristics and Pre-Operative Embolization

Wael Ibrahim, PhD\* Hiba Abduljawad, MBBCh BAO NUI\*\*

Juvenile nasopharyngeal angiofibroma (JNA) is a benign highly vascular tumor. It almost exclusively affects male adolescents and young adults. Nasal blockage and recurrent epistaxis are the classic symptoms. Cross-sectional imaging is vital for accurate diagnosis and operative planning. Pre-operative embolization is frequently performed to decrease blood loss and has especially facilitated endoscopic resection.

A sixteen-year-old male presented with one-month complaint of unilateral nasal blockage and frequent epistaxis. Angiofibroma was diagnosed by CT and MRI. Angiography followed by embolization was performed 24 hours prior to endoscopic surgical resection. The reported blood loss was less than 50 ml. No complications were encountered.

Bahrain Med Bull 2016; 38(4):230 - 232

JNA is a rare vascular tumor that accounts for 0.05% to 0.5% of all head and neck neoplasms; however, it is the most common tumor of the nasopharynx in young males<sup>1</sup>. The etiology of JNA remains unknown; however, the association with androgen receptors, chromosomal alterations and growth factors has been described<sup>2-4</sup>.

The term angiofibroma was first used by Friedberg in 1940. The name indicates fibrous and vascular components, which of these is the origin, is a matter of debate<sup>5</sup>. CT and MRI imaging could achieve the diagnosis.

The aim of this presentation is to report a case of Juvenile Nasopharyngeal Angiofibroma, which was managed by superselective embolization prior to endoscopic surgical resection.

## THE CASE

A sixteen-year-old male presented with a one-month complaint of unilateral nasal blockage and frequent epistaxis. No other physical or laboratory abnormality detected. Plain paranasalsinuses and CT revealed left-sided posterior nasal polypoidal mucosal thickening occluding the left choanae and extending posteriorly through nasopharyngeal cavity and widening of left sphenopalatine foramen with bowing of posterior maxillary wall "Holman-Miller sign". Appreciable infiltration of the medial wall of the base of pterygoid plates was found, see figure 1.

Enhanced MRI revealed a posterior nasopharyngeal mass measuring 3.2 cm x 2.2 cm, appearing iso intense on T1 weighed images and of heterogeneous intensity at T2WI with subtle hyperintense foci, and thin flow voids visible on T2 weighed images, see figure 1.

Figure 1: Contrast Enhanced Paranasal-Sinuses MRI T1WI Revealed a Posterior Nasopharyngeal Mass Isointense Lesion. The Mass Was Seen Originating from Sphenopalatine Foramen

The mass was seen originating from sphenopalatine foramen causing its subsequent widening. It extends medially into the nasopharynx, laterally through pterygopalatine fossa. Pterygomaxillary fissure was widened, and the mass is infiltrating the base of pterygoid plates and extended anteriorly. Bowing of the posterior wall of maxillary antrum anteriorly "Holman-Miller sign" was found. No intracranial or cavernous sinus invasion found, as well as no sphenoidal sinus invasion, see figure 2. The mass showed evident post-gadolinium enhancement suggestive of hypervascularity. Angiography followed by embolization was performed 24 hours prior to endoscopic surgical resection. The reported blood loss was less than 50 ml.

 Head of Department Consultant Interventional Radiology
Senior House Officer Department of Diagnostic Imaging King Hamad University Hospital The Kingdom of Bahrain E-mail: wael.ibrahim@khuh.org.bh

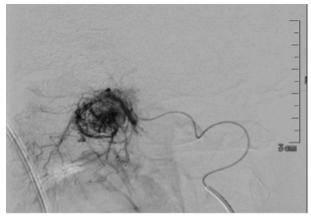

Figure 2: Super Selective Coaxial Angiogram of Distal Left Internal Maxillary Artery

No complications were encountered, and the patient was discharged home on the third day.

The procedure initiated by securing the right common femoral artery with 5 F sheaths, through which 5 F Win catheter was advanced through right common iliac artery to the abdominal aorta, the catheter was advanced to the aortic arch followed by arch aortogram delineating the arch vessels. Cannulation of left CCA was performed followed by carotid angiogram showing ICA and ECA as well as the blush of the nasopharyngeal angiofibroma. Selective cannulation of left ECA using a coaxial micro catheter over micro wire was achieved. Angiogram revealed the feeding vessels of the tumor which originated mainly from the left internal maxillary artery.

Embolization of the feeding arteries was performed using diluted tri-acryl gelatin microspheres 300-500  $\mu$ m under fluoroscopy, and continued until complete stasis of the flow at feeding artery was achieved with total absence of tumor blush; furthermore, the main feeder artery was embolized by using a 3 mm x 6mm 0.010 HydroFill Endovascular Embolizing coil.

Post procedure angiogram revealed successful embolization with significant tumor blush reduction, see figure 3.

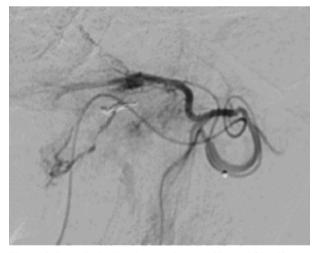

Figure 3: Post-Embolization Angiogram Showed Significant Reduction in Blush

Femoral access sheath was removed and hemostasis was secured by manual compression and pressure bandage.

No complications were encountered during or immediately after the procedure.

## DISCUSSION

Although histologically benign, JNA could display aggressive behavior by causing local destruction and invasion. Typically, males between 15-29 years of age and present with a history of nasal blockage and epistaxis. Nasal speech, proptosis, facial asymmetry and many others could occur with advanced disease<sup>6</sup>. The tumor is thought to originate from the sphenopalatine fossa, and it could extend to any direction<sup>6,7</sup>. Skull base and intracranial invasions at presentation are not rare<sup>8</sup>. JNA takes the pathway of highest resistance to reach its destination<sup>7</sup>. Diagnostic imaging is the corner stone for evaluation and treatment of JNA<sup>9</sup>. CT is important for delineating bony erosions and remodeling, which is used for staging of the tumor<sup>9-11</sup>.

MRI is superior to CT in detecting intracranial extension. JNA appears as hypo or iso-intense mass in T1 or heterogonous on T2 weighted images due to the fibrous component, but show intense enhancement with gadolinium<sup>10</sup>.

Angiography in early arterial phase would reveal dense blush consistent with the venous phase<sup>9</sup>. JNA blood supply is from the ipsilateral external carotid artery and usually from internal maxillary artery branches, also could be from ascending pharyngeal and palatine arteries<sup>11</sup>. Bilateral blood supply from both external carotid systems was reported<sup>12</sup>.

Embolization is an urgent procedure to stop an intractable hemorrhage or commonly elective in the preoperative stage. The definite treatment is by open surgical or endoscopic approach. Adjunct preoperative embolization is intended to decrease blood loss, operative time and reduce the risk of recurrence<sup>13</sup>.

The most dreaded complication (although rare) is the migration of embolizing material to the intracranial circulation which has grave neurological sequelae; it could lead to blindness, internal carotid stroke, facial necrosis, cranial nerve palsies and vertebrobasilar stroke<sup>14,15</sup>. Minor complications include shortterm pain, headache and facial edema<sup>15</sup>. Embolization must be performed 24 to 48 hours prior to surgical resection to avoid revascularization<sup>16</sup>.

Most studies found a significant reduction in blood loss in pre embolized cases, but some found no advantage<sup>17-22</sup>. In addition, some studies found that embolization makes tumor resection difficult by obscuring the tumor borders<sup>23,24</sup>.

Percutaneous embolization is an alternative to the classic transarterial approach. Some studies have successfully used Onyx<sup>25,26</sup>. In addition, a hybrid approach has been described<sup>27</sup>.

### CONCLUSION

A mass in the sphenopalatine fossa that enhances with contrast on CT or MRI in the appropriate age group should raise the suspicion of JNA. Interventional radiology has a essential role in diagnosis and management of this tumor. Careful pre-operative embolization is a safe procedure which could decrease intraoperative blood loss.

Author Contribution: All authors share equal effort contribution towards (1) substantial contribution to conception and design, acquisition, analysis and interpretation of data; (2) drafting the article and revising it critically for important intellectual content; and (3) final approval of manuscript version to be published. Yes.

Potential Conflicts of Interest: None.

Competing Interest: None.

Sponsorship: None.

Acceptance Date: 30 June 2016.

**Ethical Approval:** Approved by the Research and Ethics Committee, King Hamad University Hospital, Bahrain.

#### REFERENCES

- Gullane PJ, Davidson J, O'Dwyer T, et al. Juvenile Angiofibroma: A Review of the Literature and a Case Series Report. Laryngoscope 1992; 102(8):928-33.
- Coutinho-Camillo CM, Brentani MM, Nagai MA. Genetic Alterations in Juvenile Nasopharyngeal Angiofibromas. Head Neck 2008; 30(3):390-400.
- Gates GA, Rice DH, Koopmann CF Jr, et al. Flutamide-Induced Regression of Angiofibroma. Laryngoscope 1992; 102(6):641-4.
- Saylam G, Yücel OT, Sungur A, et al. Proliferation, Angiogenesis and Hormonal Markers in Juvenile Nasopharyngeal Angiofibroma. Int J Pediatr Otorhinolaryngol 2006; 70(2):227-34.
- Beham A, Beham-Schmid C, Regauer S, et al. Nasopharyngeal Angiofibroma: True Neoplasm or Vascular Malformation? Adv Anat Pathol 2000; 7(1):36-46.
- 6. Nicolai P, Schreiber A, Bolzoni Villaret A. Juvenile Angiofibroma: Evolution of Management. Int J Pediatr 2012; 2012:412545.
- Sennes LU, Butugan O, Sanchez TG, et al. Juvenile Nasopharyngeal Angiofibroma: The Routes of Invasion. Rhinology 2003; 41(4):235-40.
- Danesi G, Panciera DT, Harvey RJ, et al. Juvenile Nasopharyngeal Angiofibroma: Evaluation and Surgical Management of Advanced Disease. Otolaryngol Head Neck Surg 2008; 138(5):581-6.
- 9. Robson CD. Imaging of Head and Neck Neoplasms in Children. Pediatr Radiol 2010; 40(4):499-509.
- Hanna M, Batra PS, Pride GL. Juvenile Nasopharyngeal Angiofibroma: Review of Imaging Findings and Endovascular Preoperative Embolization Strategies. Neurographics 2014; 4(1):20-32.
- Riascos R, Lazor J, Squires JH, et al. Imaging and Anatomic Features of Juvenile Angiofibroma. Neurographics 2011; 1(2):84-9.
- Wu AW, Mowry SE, Vinuela F, et al. Bilateral Vascular Supply in Juvenile Nasopharyngeal Angiofibromas. Laryngoscope 2011; 121(3):639-43.
- Crimmins M, Banihashemi MA, Gobin YP, et al. Endovascular Management of Tumors of the Head, Neck and Spine. PanVascular Medicine 2015:2613-5.

- Geibprasert S, Pongpech S, Armstrong D, et al. Dangerous Extracranial-Intracranial Anastomoses and Supply to the Cranial Nerves: Vessels the Neurointerventionalist Needs to Know. AJNR Am J Neuroradiol 2009; 30(8):1459-68.
- Ogawa AI, Fornazieri MA, da Silva LV, et al. Juvenile Angiofibroma: Major and Minor Complications of Preoperative Embolization. Rhinology 2012; 50(2):199-202.
- Duffis EJ, Gandhi CD, Prestigiacomo CJ, et al. Head, Neck, and Brain Tumor Embolization Guidelines. J Neurointerv Surg 2012; 4(4):251-5.
- Li JR, Qian J, Shan XZ, et al. Evaluation of the Effectiveness of Preoperative Embolization in Surgery for Nasopharyngeal Angiofibroma. Eur Arch Otorhinolaryngol 1998; 255(8):430-2.
- Glad H, Vainer B, Buchwald C, et al. Juvenile Nasopharyngeal Angiofibromas in Denmark 1981-2003: Diagnosis, Incidence, and Treatment. Acta Otolaryngol 2007; 127(3):292-9.
- Midilli R, Karci B, Akyildiz S. Juvenile Nasopharyngeal Angiofibroma: Analysis of 42 Cases and Important Aspects of Endoscopic Approach. Int J Pediatr Otorhinolaryngol 2009; 73(3):401-8.
- Ballah D, Rabinowitz D, Vossough A, et al. Preoperative Angiography and External Carotid Artery Embolization of Juvenile Nasopharyngeal Angiofibromas in a Tertiary Referral Paediatric Centre. Clin Radiol 2013; 68(11):1097-106.
- Lutz J, Holtmannspötter M, Flatz W, et al. Preoperative Embolization to Improve the Surgical Management and Outcome of Juvenile Nasopharyngeal Angiofibroma (JNA) in a Single Center: 10-Year Experience. Clin Neuroradiol 2015.
- Mohammadi M, Saedi B, Basam A. Effect of Embolisation on Endoscopic Resection of Angiofibroma. J Laryngol Otol 2010; 124(6):631-5.
- 23. Lloyd G, Howard D, Phelps P, et al. Juvenile Angiofibroma: The Lessons of 20 Years of Modern Imaging. J Laryngol Otol 1999; 113(2):127-34.
- Andrade NA, Pinto JA, Nóbrega Mde O, et al. Exclusively Endoscopic Surgery for Juvenile Nasopharyngeal Angiofibroma. Otolaryngol Head Neck Surg 2007; 137(3):492-6.
- 25. Gemmete JJ, Patel S, Pandey AS, et al. Preliminary Experience with the Percutaneous Embolization of Juvenile Angiofibromas Using Only Ethylene-Vinyl Alcohol Copolymer (Onyx) for Preoperative Devascularization Prior to Surgical Resection. AJNR Am J Neuroradiol 2012; 33(9):1669-75.
- Gao M, Gemmete JJ, Chaudhary N, et al. A Comparison of Particulate and Onyx Embolization in Preoperative Devascularization of Juvenile Nasopharyngeal Angiofibromas. Neuroradiology 2013; 55(9):1089-96.
- 27. Gemmete JJ, Chaudhary N, Pandey A, et al. Usefulness of Percutaneously Injected Ethylene-Vinyl Alcohol Copolymer in Conjunction with Standard Endovascular Embolization Techniques for Preoperative Devascularization of Hypervascular Head and Neck Tumors: Technique, Initial Experience, and Correlation with Surgical Observations. American Journal of Neuroradiology 2010; 31(5):961-6.